



PATIENT PRESENTING CLINICAL SIGNS

Tobi Racinski History: Weight loss, anorexia.

SPECIES Physical Examination: N/A.

Feline Urinalysis: N/A.

CBC: Normal.

BREED Serum Biochemistry: Normal.

DSH Radiographic Findings: N/A.

SEX

FS

AGE

9 years

WEIGHT

Normal trigone, proximal urethra (0.2 cm), and iliac blood vessels.

Normal iliac lymph nodes. Ureters not visualized.

Normal renal size (left 3.7 cm, right 3.9 cm), echogenic appearance, cortico-medullary differentiation, pelvis and capsule.

INTERPRETED BY

Remo Lobetti, BVSc,
MMedVet (Med), PhD, Dipl.
ECVIM

Reproductive System

N/A.

IMAGING PERFORMED BY

Sonya Myers, DVM

Adrenal Glands

Normal shape, echogenic appearance, size, and position. Left 0.32 cm, right 0.36 cm.

HOSPITAL NAME

Oviedo Veterinary Care and
Emergency

Spleen

Normal size (0.6 cm) and echogenic appearance. Smooth homogenous parenchyma, regular curvilinear capsule, and normal vasculature. No evidence of inflammatory, neoplastic, infarction, or infiltrative changes noted.

REFERRING VET

Dr Clark

Liver

Normal size, echogenic appearance, portal markings, and regular curvilinear capsule. No nodules or masses evident. Full gall bladder containing small amount of hyperechogenic sediment. Normal thickness and appearance of the gall bladder wall. Normal bile duct (0.2 cm).

INVOICE

303141

Gastrointestinal

DATE

7/24/22

Normal appearance of the, duodenum, small intestine, ileo-cecal junction, and colon with no loss of layering, normal wall thickness (duodenum 0.24 cm, jejunum 0.24 cm) and peristaltic activity, and no distension of the lumen. Large mottled echogenic solid vascularized irregular mass (3.4 x 4.1) that appears to be involving the cardia and gastric fundus and extending into lumen of the stomach. Hyperechogenic appearance of the mesentery around the stomach.



PATIENT *Pancreas*

Tobi Racinski

Normal size (right 1.1 cm), echogenic appearance, and curvilinear capsule. Normal echogenic appearance of the mesentery and fat surrounding the pancreas.

SPECIES *Free Abdomen*

Feline

Normal mesenteric lymph nodes (1.8 cm).
No ascites.

BREED

DSH

ULTRASONOGRAPHIC FINDINGS

SEX

Primary Findings:

FS

- Gastric mass.

AGE

Secondary Findings:

9 years

- Gall bladder sediment.

WEIGHT

INTERPRETATION OF THE FINDINGS & FURTHER RECOMMENDATIONS

The most likely etiology for the mass would be neoplasia (carcinoma, sarcoma, lymphoma) with a granuloma a less likely differential diagnosis.

INTERPRETED BY

Remo Lobetti, BVSc,
MMedVet (Med), PhD, Dipl.
ECVIM

Further assessment would be 3-view thoracic radiographs, FNA cytology, and if FNA non-diagnostic then gastroscopy with biopsies.

Specific therapy would be dependent on an etiological diagnosis. Surgery excision does not appear to be feasible, however, if it is being considered then a CT scan would be recommended.

IMAGING PERFORMED BY

Sonya Myers, DVM

HOSPITAL NAME

Oviedo Veterinary Care and
Emergency

REFERRING VET

Dr Clark

INVOICE

303141

DATE

7/24/22



PATIENT **IMAGES**
 Tobi Racinski **Stomach**

SPECIES
 Feline
BREED
 DSH
SEX
 FS
AGE
 9 years
WEIGHT



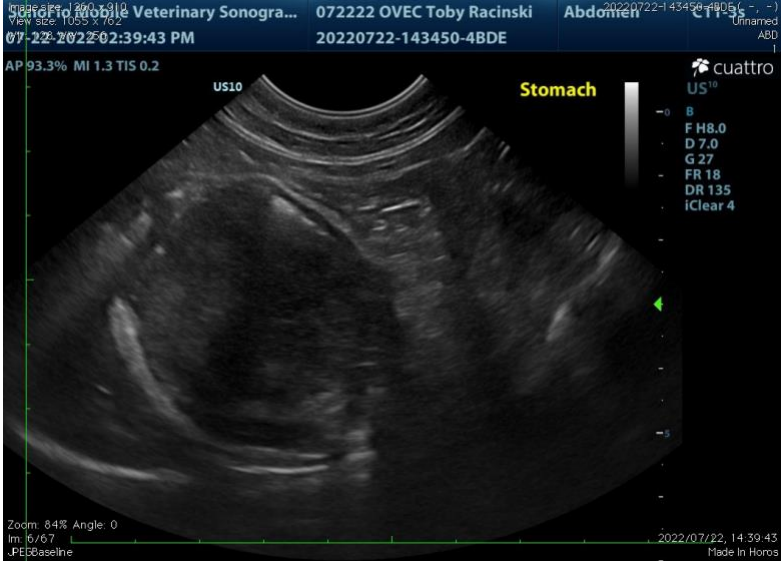

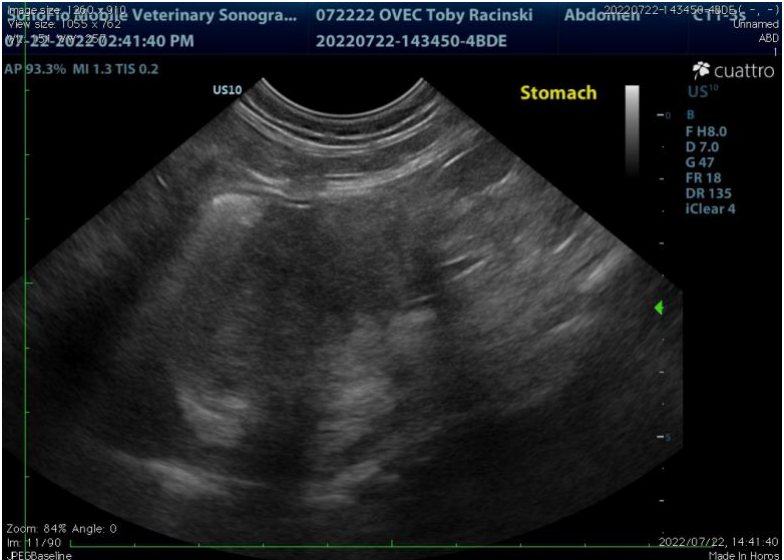

INTERPRETED BY

Remo Lobetti, BVSc,
 MMedVet (Med), PhD, Dipl.
 ECVIM

IMAGING PERFORMED BY

Sonya Myers, DVM

HOSPITAL NAME

Oviedo Veterinary Care and
 Emergency

REFERRING VET

Dr Clark

INVOICE

303141

DATE

7/24/22

The information and recommendations provided are based on the images presented by the referring veterinarian. No evaluation can be communicated regarding pathology that was not visible in the image/video clips provided.

Thank you for this referral. If the clinical or image interpretation does not parallel your findings or if I can be of any further assistance, please contact me.

Remo Lobetti, BVSc, MMedVet (Med), PhD, Dipl. ECVIM (Internal Medicine)
rlobetti@mweb.co.za